## **The Circulatory System**



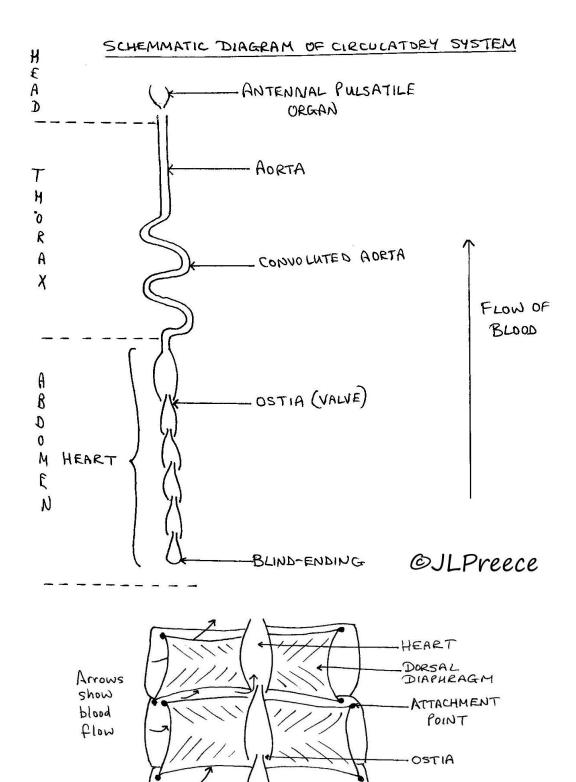

SCHEMMATIC DIAGRAM OF DORSAL DIAPHRAGM

@JLPreece





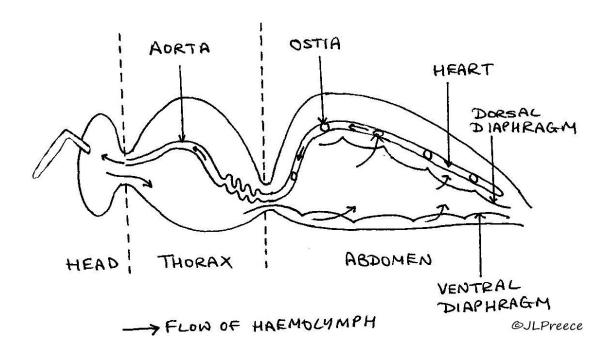

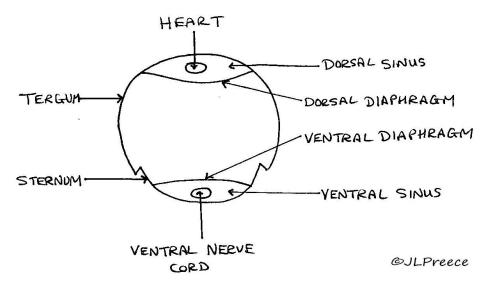

TRANSVERSE SECTION THROUGH ABDOMEN